QUIZ SECTION

The following examples may seem familiar to you, but at this time not only the measurements but also the correct diagnoses are required. Note that there may be more than only one abnormality in a single example!

	P mitrale	I° AV block	LGL syndrome	WPW syndrome	Complete bundle branch block	None of the answers provided
ECG 1 						
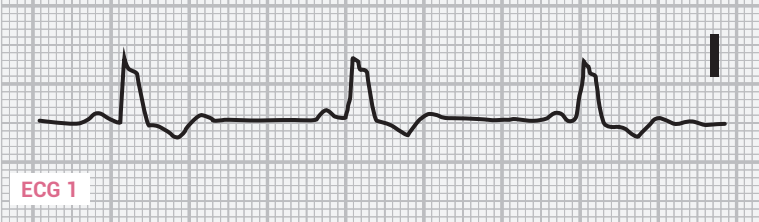

ECG 2 						
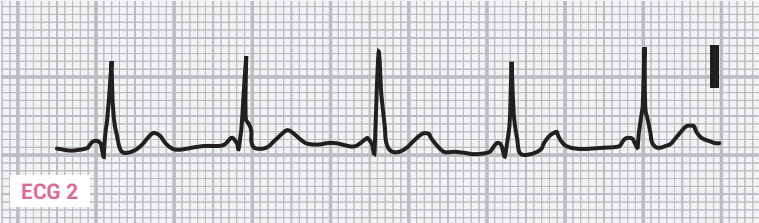

ECG 3 						

	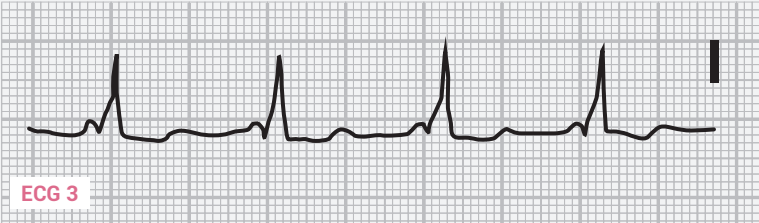 P mitrale	I° AV block	LGL syndrome	WPW syndrome	Complete bundle branch block	None of the answers provided
ECG 4  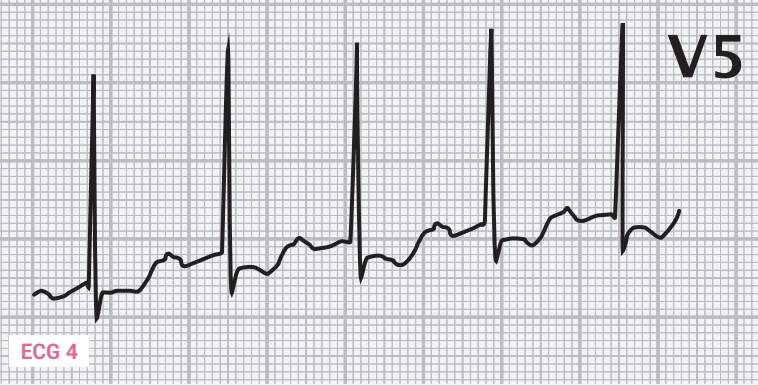 V5						
ECG 5  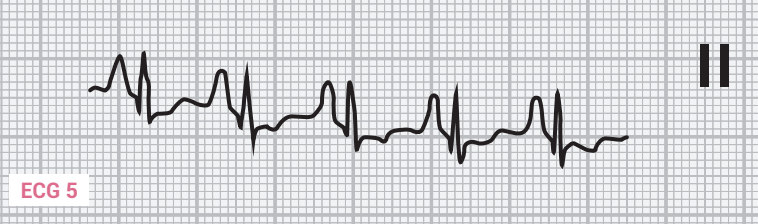 II						
ECG 6  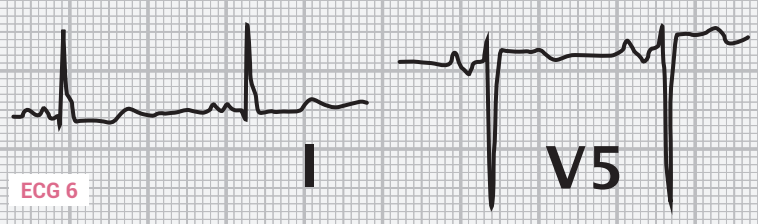 I V5						
ECG 7  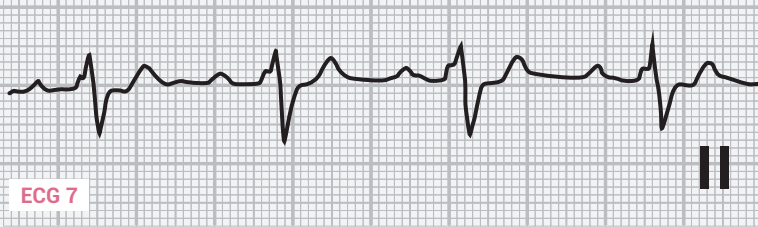 II						